#### **Review Article**

# Diagnostic Challenges of Low-Grade Central Osteosarcoma of Jaw: a Literature Review

# Seyd Hosein Tabatabaei<sup>a</sup>, Gholamreza Jahanshahi<sup>b</sup>, Farzad Dehghan Marvasti<sup>c</sup>

<sup>a</sup> Dept. of Oral and Maxillofacial Pathology, Yazd Dental School, Shahid Sadughi University of Medical Sciences, Yazd, Iran.

<sup>b</sup> Dept. of Oral and Maxillofacial Pathology, Isfahan Dental School, Isfahan University of Medical Sciences, Isfahan, Iran.

<sup>c</sup> Student of Dentistry, Dept. of Oral and Maxillofacial Pathology, Yazd Dental School, Shahid Sadughi University of Medical Sciences, Yazd, Iran.

KEY WORDS	ABSTRACT
Diagnostic Challenges;	Low Grade Central Osteosarcoma (LGCO) is a rare subtype of osteosarcoma that is
Low Grade Central Osteo-	less aggressive than conventional osteosarcoma. The importance of LGCO lies in the
sarcoma;	fact that regarding microscopic and radiographic features, it occasionally simulates
Jaw	some benign jaw lesions and would consequently be misdiagnosed in many patients.
	The present study was conducted to collect the information and descriptive analyses
	related to ten cases reported between 1987 and 2010, including a sample reported by
	the authors emphasizing on diagnostic errors and the prevailing misdiagnosis. The
	aforementioned reports were gathered in full-texts through Google and PubMed search
	engines.
	Conclusion: The results of this study showed that the pathologists should exactly
Received January 2014;	evaluate the clinical, radiographic, and histopathologic features in order to observe the
Received in revised form April 2014; Accepted July 2014.	evidence of invasion.
	Corresponding Author: Jahanshahi Gh., Dept. of Oral and Maxillofacial Pathology, School of Dentistry, Isfahan University of Medical Sciences, Isfahan, Iran. Tel: +98-311-7923831-3 Email: jahanshahi@dnt.mui.ac.ir

Cite this article as: Tabatabaei SH, Jahanshahi GR., Dehghan Marvasti F. Diagnostic Challenges of Low-Grade Central Osteosarcoma of Jaw: a Literature Review. J Dent Shiraz Univ Med Sci., June 2015; 16(2): 62-67.

### Introduction

Osteosarcoma is the most common primary malignant bone tumor with nonhematopoietic origin in children and adolescents [1-6] in which the mesenchymal neoplastic cells are able to produce osteoid or immature bone. [7-8] About 4-13% of skeletal osteosarcomas may arise in the jaws. [9-17] Many investigators believe that gnathic osteosarcomas are less aggressive than the long bone tumors. [3] However, many recent clinicopathologic studies suggest that most of gnathic osteosarcomas are among high-grade lesions. [3, 18-20] Low-grade lesions occur rarely; they are divided into two subgroups of low-grade central osteosarcoma (LGCO) and parosteal osteosarcoma. [1, 21] LGCO generally represents 1-2% of all skeletal osteosarcomas. [13, 22] This rare subtype is less aggressive than the other more frequent types, and has a small risk of metastasis capability with fairly good prognosis. [22]

The significance of LGCO lies in the fact that regarding microscopic and radiologic features, it occasionally simulates some benign jaw lesions and is usually misdiagnosed as a fibrous dysplasia or sometimes other gnathic benign proliferations; [22-37] thus the patient would be deprived of proper and sufficient treatment. Inadequate treatment results in recurrence [15] which in turn increases the degree of malignancy and chance of metastasis. [15, 22]

A limited amount of study has been published on gnathic LGCO. With respect to rarity of this lesion in any large series of investigating skeletal osteosarcomas, [28] data related to this subtype is not separately collected.

Therefore, this study reviewed the literature to collect the information and descriptive analyses related to 10 rare cases reported from 1987 to 2010 including a reported sample by the authors in 2010, [37] with em-

phasis on epidemiologic, radiographic, and microscopic aspects as well as diagnostic errors. The abovementioned reports were gathered in full-texts through-Google and PubMed search engines.

## **Epidemiologic Features**

The investigated gnathic LGCO samples were in a wide age range from 18 to 69 years with the mean age of 35. [24, 31-38]Most of the gnathic osteosarcomas have been diagnosed in the third and fourth decades oflife; [3, 39] four cases were in the second decade and six in the third or higher. The mean age of men at the time of diagnosis of the lesion (45 years) was higher than women (25 years); [24, 32-38] however, the mean age of patients was similar to other related studies. [3, 39] Some reports about conventional osteosarcoma have indicated a slight male predominance, [24, 40-45] although others have reported a higher predominance in females. [9, 46-47] In our study of 10 LGCO samples, 7 were female (70%) and 3 were male (30%), representing a female predominance.

#### **Clinical Features**

Some studies have shown an equal frequency of gnathic osteosarcomas in both jaws, [9, 46] while some others have reported prevalenceofosteosarcoma in mandible more than the maxilla. [45]

In the investigated LGCO samples, mandibular involvement was twice as much as the maxilla (3.7= maxilla/mandible) [22, 24, 34-38] as well as conventional osteosarcoma. [9, 15, 43, 46, 49] In our study, mandibular lesions showed more tendency to involve the body (5.7 cases) [24, 32, 34-35, 38] and maxillary lesions were common in the alveolar ridge (3.3 cases). [31-33]

The main symptoms of conventional osteosarcoma are pain and swelling [15, 48-50] and the average time interval from presenting symptoms to diagnosis is 3-5 months. [41] However, gnathic LGCO usually appears in form of long-time swelling with no pain. [35] In 70% of cases of this study, the lesion initiated in the form of a painless swelling [24, 32, 34-38] and the interval between symptom expression and diagnosis was 24 months. [24, 31-38]

## **Radiographic Features**

Like other body bones, [11, 51-53] gnathic LGCOsmight be radiographically shown as osteolytic, osteoblastic, or mixed lesions with irregular margins. [53] Some specific radiographic features are ill-defined margins and cortical plate destruction with or without invasion into soft tissues, irregular widening of periodontal ligament space and the sunray appearance; however, these features are not always seen. [28, 54]

Based on the radiographic findings, in two cases out of all investigated samples, there were misdiagnosis of a giant cell granuloma [31] and a benign fibroosseous lesion. [37]

In this study, the radiographic features of 7 cases [24, 32-34, 36-38] were in favor of malignancy on the onset, but occasionally these important features were neglected (Figure 1). These aggressive radiographic features included destruction of lamina dura and widening of periodontal ligament space (n=3), diffused mixed radiolucency (a cloudy appearance) (n=4), ill-defined margins (n=5), cortical destruction (n=5), and soft tissue invasion (n=3).

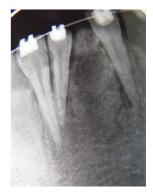

Figure 1: The periapical radiograph of our case showing widening of the periodontal ligament space and a coarse trabecular pattern. These important features were neglected.

#### **Histopathologic Feature**

LGCO is a well-differentiated malignant neoplasm that is observed as a spindle cell fibroblastic proliferation with low cellularity, without significant atypia; and low mitotic figures (less than 4 mitoses per 10HPF) with a variable osteoid production that may be seen in abundant layers of irregular calcified or scattered layers of osteoid. [28, 36]

With respect to the quality of osteoid distribution, the amount of present collagen, presence of myxoid changes, and the benign lesion it mimics, there are many patterns describing this tumor, including fibrous dysplasia-like, osteoblastoma-like, desmoplastic fibroma-like, parosteal-like, chondromyxoid fibroma-like; however, their occurrence is rare. [26, 28, 54-60]

The LGCO was diagnosed initially based on inci-

sional biopsy in 5 cases [28, 32-33, 35-36] out of all investigated samples. In 3 cases, [24, 31, 34] after excisional biopsy, the initial diagnosis was finally changed from central giant cell granuloma, [31] fibrous dysplasia, [24] and chondromyxoid fibroma [34] to LGCO.

In two investigated samples the lesion that had been first diagnosed as a fibrous dysplasia turned to LGCO with focal area of high-grade osteosarcoma in later recurrences with lesion development in adjacent structures. The proliferation of spindle cells with defined atypia and production of osteoid, chondroid, and formation of irregular osteoid trabeculae were observed. [22, 37] One patient died due to development of the lesion into his vital structures. [24]

# Differential Diagnoses and Misdiagnosis

The most important feature for correct diagnosis of gnathic LGCO and precluding the misdiagnosis with benign lesions is the observation of clinical symptoms as well as radiographic and histopathologic features of invasion. These features include poor margination of lesion, cortical bone destruction, and invasion into soft tissues. [35] However, histological characteristics, including cellularity amount, cellular atypia, and mitotic activity rate are not very helpful. [36] Therefore, interpretation of small biopsies is very difficult, unless there are definite radiographic evidences showing the presence of an aggressive lesion. [35] Therefore, an excisional biopsy specimen must contain a large and enough part of the tumoral tissue, whilst careful clinical and histopathological evaluation is also required.

Evaluation of cases in this study showed that in most cases (80%) the pathologists were suspicious of a malignant lesion based on radiographic features (Figure 1); although for exact diagnosis, we should not rely on radiographic features alone. [54] Like most reports [27-28, 57] among investigated samples, the highest number of misdiagnosis belonged to fibrous dysplasia (2.3 cases). [22, 24, 37]

Relatively, low cellular fibroblastic stroma in fibrous dysplasia and LGCO contained spindle cells that produce collagen; however, spindle cells in LGCO have a tendency to arrange in form of crossover groups which are not shown typically in fibrous dysplasia. Although cellular atypia is minimum in LGCO, it holds the most important diagnostic features (Figure 2), since fibrous dysplasia never shows cellular atypia. From the morphological point of view, spindle-shaped nuclei of LGCO are longer and thinner than their fat and small counterparts in fibrous dysplasia. Mitotic figures are hardly ever observed in fibrous dysplasia, whereas in LGCO, at least some mitotic figures are seen. [57]

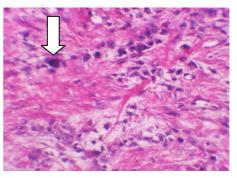

**Figure 2:** Minimal cellular atypia (white arrow) in our case, constructing the most important diagnosis features since fibrous dysplasia never shows cellular atypia (H&E staining, x40 magnification).

The most important factor for differentiation of LGCO from fibrous dysplasia is to observe an infiltrative growth pattern. These patterns are described as surrounding pre-existed bone trabeculae with tumor, tumoral cells infiltration into bone marrow, cortex destruction by tumor, and tumor invasion into soft tissues. [37, 57] Based on the quality of ossification in LGCO, three different patterns have been reported so far including fibrous dysplasia-like, parosteal osteosarcoma-like, and desmoid-like. [57]

Fibrous dysplasia-like type includes irregular spicules of woven bone that sometimes resembles the classic pattern of Chinese script writing. [37, 57] However, compared to the branched, delicate, and curvilinear trabeculae in fibrous dysplasia, the coarseness of bone trabeculae in LGCO is a useful guide [13] (Figure 3). LGCO may resemble parosteal osteosarcoma from the microscopic point of view. Both of these lesions have low cellularity, low amount of mitosis and minimum cellular atypia. [25-26] LGCO may show long and parallel strips of lamellar bone that is microscopically non-diagnosable from parosteal osteosarcoma. [57] In this case, radiographic control is very useful to verify the tumor inter-medullary origin. [26, 35] Desmoid-like pattern has the least prevalence. Desmoplastic fibroma is a benign bony neoplasm formed from fibroblastic and myofibroblastic proliferation in a heavy collagenous stroma and like LGCO, it can destroy cortex and infiltrate into soft tissues. [57] No osteoid production is observed in desmoplastic fibroma and it lacks mitotic figures. [15, 58] Osteoblastoma-like osteosarcoma is a rare variant of osteosarcoma (1.1-1.4%). [26, 59] Histopathologic findings of this tumor are composed of osteoblastoma-like regions of cellular sheets with round nuclei, with or without prominent nucleolus mixed with spindle stroma in conjunction with various amounts of lace-like osteoid. There is no bone formation in this tumor; nevertheless, observing an infiltrative pattern is a diagnostic indication for osteosarcoma .Of course, an infiltrative pattern might be seen rarely in curetted biopsy specimen. [59]

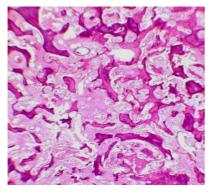

**Figure 3:** Fibrous dysplasia-like pattern in our case. Coarseness of bone trabeculae was neglected. This feature, in comparison with the branched, delicate, and curvilinear trabeculae in fibrous dysplasia is the most beneficial feature in favor of LGCO (H&E staining, x10 magnification).

Therefore, while radiographic features suggest an aggressive lesion, the biopsy should contain peripheral areas of the tumor or the overlying cortical bone. [60]

Chondromyxoid fibroma-like osteosarcoma is a completely rare subgroup of low-grade osteosarcoma. [38, 55] Similar to its benign counterpart, chondromyx-oid- like osteosarcoma includes some loosely aggregations of stellate, spindle, or polygonal cells in a myx-oidstroma. Although the most important diagnostic feature is the production of osteoid by tumor cells, this feature has never been observed in chondromyxoid fibroma. [55, 61]

Solid areas of an aneurismal bone cyst might sometimes be mistaken for LGCO. Aneurismal bone cyst is a benign lesion that hardly ever occurs in craniofacial area. Solid type of this lesion comprises only 5% of all cases and its occurrence in jaws is extremely rare. Aneurismal bone cyst is more cellular than LGCO and has a prominent mitotic activity. [62]

### Conclusion

For early diagnosis of gnathic LGCO and preclusion of misdiagnosis as a benign lesion, the pathologists should exactly evaluate the clinical and radiographic features in order to observe the peripheral border, cortical bone destruction, and invasion to the soft tissues.

An excisional biopsy, which includes overlying soft tissue, cortical bone, and the medullary portion of the lesion is needed and curettage should not be done. By thorough evaluation of various sections of specimen, two important features should be taken into account: 1-Osteoid production by tumor cells 2- Any observable infiltrative pattern. Therefore, the general histomorphologic appearance of the lesion might be more helpful than surveying cellular features.

#### **Conflict of Interest**

None to declare.

## References

- Raymond AK, Ayala AG, Knuutil S. Conventional osteosarcoma. In, Fletcher CD, Unni KK, Mertens F (ed). Pathology and genetic of tumors of soft tissue and bone. 1st ed. Lyon: IARCPress; 2002. p. 264-270.
- [2] Warnock G. Malignant neoplasms of the gnathic bones. In, Thompson LD, Goldblum JR (ed). Head and neck pathology. 1st ed. Amsterdam: Elsevier; 2006. p. 492-497.
- [3] Neville B, Damm DDD, Allen DD Cm, Bouguot J. Oral and maxillofacial pathology. 3rd ed. St.Louis: Saunders; 2009. p. 660-664.
- [4] Rajendran R. Benign and malignant tumors of the oral cavity. In: Rajendran R, Sirapathosundram B (ed). Shafer's textbook of oral pathology. 6th ed. India: Elsevier; 2009. p.169-173.
- [5] Zarbo RJ, Carlson ER. Malignancies of the jaw. In: Regezi JA, Sciubba JJ, Jordan RK (ed). Oral pathology. 5th ed. St.Louis: Saunders; 2008. p. 315-321.
- [6] Bonadona G, della Cuna GR. Osteosarcoma. In: Bonadona G, Robustelli della Cuna G, editors. Handbook of Medical Oncology. 1st ed. Milano: Masson S.P.A, Milano; 1988. p. 708-718.
- [7] Martínez-Tello FJ, Navas-Palacios JJ. The ultrastructure of conventional, parosteal, and periosteal osteosarcomas. Cancer 1982; 50: 949-961.
- [8] Lanzkowsky P. Malignant bone tumors. In, Reader A, editor. Manual of pediatric hematology and oncology. 3rd

ed., London: Academic press; 2000. p. 550-570.

- [9] Delgado R, Maafs E, Alfeiran A, Mohar A, Barrera JL, Zinser J, et al. Osteosarcoma of the jaw. Head Neck 1994; 16: 246-252.
- [10] Clark JL, Unni KK, Dahlin DC, Devine KD. Osteosarcoma of the jaw. Cancer 1983; 51: 2311-2316.
- [11] Bertoni F, Dallera P, Bacchini P, Marchetti C, Campobassi A.The Istituto Rizzoli-Beretta experience with osteosarcoma of the jaw. Cancer 1991; 68: 1555-1563.
- [12] Chindia ML. Osteosarcoma of the jaw bones. Oral Oncol 2001; 37: 545-547.
- [13] Dorfman HD, Czerniak B. Bone tumors. 1st ed. St. Louis, Mo: Mosby; 1998. p.559-606.
- [14] Caron AS, Hajdu SI, Strong EW. Osteogenic sarcoma of the facial and cranial bones. A review of forty-three cases. Am J Surg 1971; 122: 719-725.
- [15] Dahlin DC, Unni KK. Bone tumors. 4th ed. Springfield, IL: Charles C. Thomas; 1986. p. 226-273, 297-300.
- [16] Vege DS, Borges AM, Aggrawal K, Balasubramaniam G, Parikh DM, Bhaser B. Osteosarcoma of the craniofacial bones. A clinico-pathological study. J Craniomaxillofac Surg 1991; 19: 90-93.
- [17] August M, Magennis P, Dewitt D. Osteogenic sarcoma of the jaws: factors influencing prognosis. Int J Oral MaxillofacSurg 1997; 26: 198-204.
- [18] Perry MC. The chemotherapy source book. 4th ed. Philadelphia: Lippincott Williams & Wilikins; 2007. p.497.
- [19] Canadian Society of Otolaryngology-Head and Neck Surgery Oncology Study Group. Osteogenic sarcoma of the mandible and maxilla: a Canadian review (1980-2000). J Otolaryngol 2004; 33: 139-144.
- [20] Fernandes R, Nikitakis NG, Pazoki A, Ord RA. Osteogenic sarcoma of the jaw: a 10-year experience. J Oral MaxillofacSurg 2007; 65: 1286-1291.
- [21] Mardinger O, Givol N, Talmi YP, Taicher S. Osteosarcoma of the jaw. The Chaim Sheba Medical Center experience. Oral Surg Oral Med Oral Pathol Oral Radiol Endod 2001; 91: 445-451.
- [22] Unni KK, Dahlin DC, McLeod RA, Pritchard DJ. Intraosseous well-differentiated osteosarcoma. Cancer 1977; 40: 1337-1347.
- [23] Regezi JA, Zarbo RJ, McClatchey KD, Courtney RM, Crissman JD. Osteosarcomas and chondrosarcomas of the jaws: immunohistochemical correlations. Oral Surg Oral Med Oral Pathol 1987; 64: 302-307.
- [24] Yamashiro M, Komori A. Osteosarcoma mimicking fibro-

us dysplasia of the jaw.Int J Oral MaxillofacSurg 1987; 16: 112-115.

- [25] Park YK, Yang MH, Choi WS, Lim YJ. Welldifferentiated, low-grade osteosarcoma of the clivus. Skeletal Radiol 1995; 24: 386-388.
- [26] Bertoni F, Bacchini P, Fabbri N, Mercuri M, Picci P, Ruggieri P, et al. Osteosarcoma. Low-grade intraosseous-type osteosarcoma, histologically resembling parosteal osteosarcoma, fibrous dysplasia, and desmoplastic fibroma. Cancer 1993; 71: 338-345.
- [27] Koury ME, Regezi JA, Perrott DH, Kaban LB. "Atypical" fibro-osseous lesions: diagnostic challenges and treatment concepts. Int J Oral MaxillofacSurg 1995; 24: 162-169.
- [28] Kurt AM, Unni KK, McLeod RA, Pritchard DJ. Lowgrade intraosseous osteosarcoma. Cancer 1990; 65: 1418-1428.
- [29] Ellis JH, Siegel CL, Martel W, Weatherbee L, Dorfman H. Radiologic features of well-differentiated osteosarcoma. AJR Am J Roentgenol 1988; 151: 739-742.
- [30] Sugano I, Tajima Y, Ishida Y, Nagao T, Nagao K, Saga N, et al. Phalangeal intraosseous well-differentiated osteosarcoma of the hand. Virchows Arch 1997; 430: 185-189.
- [31] Antony G, Varghese M, Sunil S, Sreenivasam BS, Devi G. Osteosarcoma of maxilla: A case of missed initial diagnosis. Oral & Maxillofacial Pathology Journal (OMPJ) 2010; 1: 33-37.
- [32] Diniz AF, Filho JA, AlencarRde C, Garcia RR, Silva MR, Ribeiro-Rotta RF, et al. Low-grade central osteosarcoma of the mandible: a case study report. Oral Surg Oral Med Oral Pathol Oral RadiolEndod 2007; 103: 246- 252.
- [33] Ruíz-Godoy RL, Meneses-García A, Mosqueda-Taylor A, De la Garza-Salazar J. Well-differentiated intraosseous osteosarcoma of the jaws: experience of two cases from the InstitutoNacional de Cancerología, México. Oral Oncol 1999; 35: 530-533.
- [34] Sinha R, Roy Chowdhury SK, Chattopadhyay PK, Rajkumar K. Low-grade osteosarcoma of the mandible. J Maxillofac Oral Surg 2010; 9: 186-190.
- [35] Zhao W, Cure J, Castro CY. Low-grade osteosarcoma of the jaw. Ann DiagnPathol 2002; 6: 373-377.
- [36] Raubenheimer EJ, Noffke CE. Low-grade intraosseous osteosarcoma of the jaws. Oral Surg Oral Med Oral Pathol Oral RadiolEndod 1998; 86: 82-85.
- [37] Jahanshahi Gh, Tabatabaei SH. Delay in diagnosis of a Low-Grade Osteosarcoma of Mandibular synphysis: a case report. Shiraz Univ Dent J 2010; 11: 177-182.

- [38] Pooja A, Susmita S. Chondromyxoid fibroma like osteosarcoma: a distinct variant of low grade osteosarcoma. J Oral Sign 2010; 2: 59-63.
- [39] Russ JE, Jesse RH. Management of osteosarcoma of the maxilla and mandible. Am J Surg 1980; 140: 572-576.
- [40] Schajowicz F, Sissons HA, Sobin LH. The World Health Organization's histologic classification of bone tumors. A commentary on the second edition. Cancer 1995; 75: 1208-1214.
- [41] Bennett JH, Thomas G, Evans AW, Speight PM. Osteosarcoma of the jaws: a 30-year retrospective review. Oral Surg Oral Med Oral Pathol Oral RadiolEndod 2000; 90: 323-332.
- [42] Regezi JA, Sciubba JJ. Oral Pathology, Clinical pathologic correlation. 3rd ed. Philadelphia: WB Saunders; 2009. p. 315-323.
- [43] Potdar GG. Osteogenic sarcoma of the jaws. Oral Surg Oral Med Oral Pathol 1970; 30: 381-389.
- [44] Bianchi SD, Boccardi A. Radiological aspects of osteosarcoma of the jaws.DentomaxillofacRadiol 1999; 28: 42-47.
- [45] Ajagbe HA, Junaid TA, Daramola JO. Osteogenic sarcoma of the jaw in an African community: report of twenty-one cases. J Oral MaxillofacSurg 1986; 44: 104- 106.
- [46] Tanzawa H, Uchiyama S, Sato K. Statistical observation of osteosarcoma of the maxillofacial region in Japan. Analysis of 114 Japanese cases reported between 1930 and 1989. Oral Surg Oral Med Oral Pathol 1991; 72: 444-448.
- [47] Oda D, Bavisoto LM, Schmidt RA, McNutt M, Bruckner JD, Conrad EU 3rd, et al. Head and Neck Osteosarcoma at the University of Washington. Head Neck 1997; 19: 513-523.
- [48] Ha PK, Eisele DW, Frassica FJ, Zahurak ML, McCarthy EF. Osteosarcoma of the head and neck: a review of the Johns Hopkins experience. Laryngoscope 1999; 109: 964-969.
- [49] Finkelstein JB. Osteosarcoma of the jaw bones. Radiol Clin North Am 1970; 8: 425-443.
- [50] Forteza G, Colmenero B, López-Barea F. Osteogenic sarcoma of the maxilla and mandible. Oral Surg Oral Med Oral Pathol 1986; 62: 179-184.
- [51] Givol N, Buchner A, Taicher S, Kaffe I. Radiological fea-

tures of osteogenic sarcoma of the jaws. A comparative study of different radiographic modalities. Dentomaxillo-facRadiol 1998; 27: 313-320.

- [52] Lee YY, Van Tassel P, Nauert C, Raymond AK, Edeiken J. Craniofacial osteosarcomas: plain film, CT, and MR findings in 46 cases. AJR Am J Roentgenol 1988; 150: 1397-1402.
- [53] Doval DC, Kumar RV, Kannan V, Sabitha KS, Misra S, Vijay Kumar M, et al. Osteosarcoma of the jaw bones. Br J Oral MaxillofacSurg 1997; 35: 357-362.
- [54] Petrikowski CG, Pharoah MJ, Lee L, Grace MG. Radiographic differentiation of osteogenic sarcoma, osteomyelitis, and fibrous dysplasia of the jaws. Oral Surg Oral Med Oral Pathol Oral RadiolEndod 1995; 80: 744-750.
- [55] Chow LT, Lin J, Yip KM, Kumta SM, Ahuja AT, King WW, et al. Chondromyxoid fibroma-like osteosarcoma: a distinct variant of low-grade osteosarcoma. Histopathology 1996; 29: 429-436.
- [56] Franceschina MJ, Hankin RC, Irwin RB. Low-grade central osteosarcoma resembling fibrous dysplasia. A report of two cases. Am J Orthop (Belle Mead NJ) 1997; 26: 432-440.
- [57] Inwards CY. Low-Grade Central Osteosarcoma versus Fibrous Dysplasia Inwards. Pathology Case Reviews 2001; 6: 22-27.
- [58] Xipell JM, Rush J. Case report 340: Well differentiated intraosseous osteosarcoma of the left femur. Skeletal Radiol 1985; 14: 312-316.
- [59] Bertoni F, Unni KK, McLeod RA, Dahlin DC. Osteosarcoma resembling osteoblastoma. Cancer 1985; 55: 416-426.
- [60] Tani T, Okada K, Shoji K, Hashimoto M, Sageshima M. Osteoblastoma-like osteosarcoma. Skeletal Radiol 2000; 29: 656-659.
- [61] Bleiweiss IJ, Klein MJ. Chondromyxoid fibroma: report of six cases with immunohistochemical studies. Mod Pathol 1990; 3: 664-666.
- [62] Capote-Moreno A, Acero J, García-Recuero I, Ruiz J, Serrano R, de Paz V.Giant aneurysmal bone cyst of the mandible with unusual presentation. Med Oral Patol Oral Cir Bucal 2009; 14: 137-140.